

PennHIP Report

Referring Veterinarian: Dr Scott Butts

Email: fowlerville@sbglobal.net

Clinic Name: Fowlerville Veterinary Clinic,
PCClinic Address: 6440 W Grand River
Fowlerville, MI 48836

Phone: (517) 223-8812

Fax: (517) 223-3040

Patient Information

Client: McMunigal, Stephanie

Patient Name: GRACE

Reg. Name:

PennHIP Num: 129201

Species: Canine

Date of Birth: 25 Mar 2018

Sex: Female

Date of Study: 11 Apr 2019

Date of Report: 17 Apr 2019

Tattoo Num:

Patient ID: 59226

Registration Num:

Microchip Num:

Breed: LABRADOR RETRIEVER

Age: 13 months

Weight: 49.6 lbs/22.5 kgs

Date Submitted: 16 Apr 2019

Findings

Distraction Index (DI): Right DI = 0.32, Left DI = 0.30.

Osteoarthritis (OA): No radiographic evidence of OA for either hip.

Cavitation/Other Findings: No cavitation present.

Interpretation

Distraction Index (DI): The laxity ranking is based on the hip with the greater laxity (larger DI). In this case the DI used is 0.32.

OA Risk Category: The DI is between 0.31 and 0.49. This patient is at mild risk for hip OA.

Distraction Index Chart:



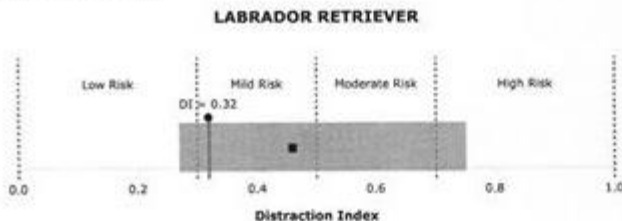

BREED STATISTICS: This interpretation is based on a cross-section of 33518 canine patients of the LABRADOR RETRIEVER breed in the AIS PennHIP database. The gray strip represents the central 90% range of DIs (0.27 - 0.73) for the breed. The breed average DI is 0.46 (solid square). The patient DI is the solid circle (0.32).

SUMMARY: The degree of laxity (DI = 0.32) falls within the central 90% range of DIs for the breed. This amount of hip laxity places the hip at a mild risk to develop hip OA. No radiographic evidence of OA for either hip.